Supplementary Material 1:

CRANIAL CT:

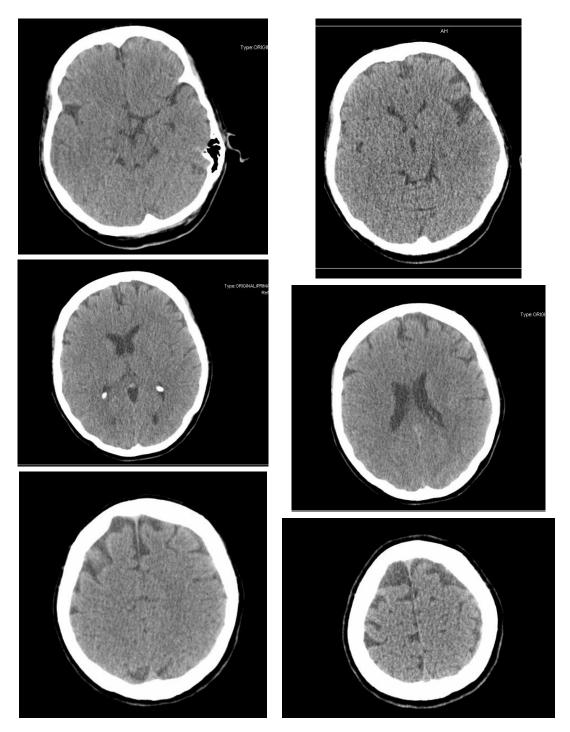

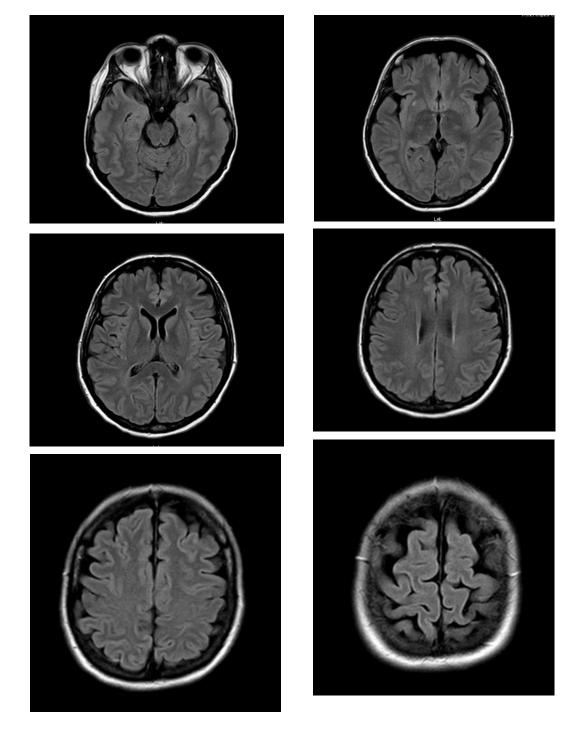

Pérez-Balaguer A, Sánchez-Rivero I. General Psychiatry 2021; 34:e100666. doi: 10.1136/gpsych-2021-100666

CRANIAL MRI: